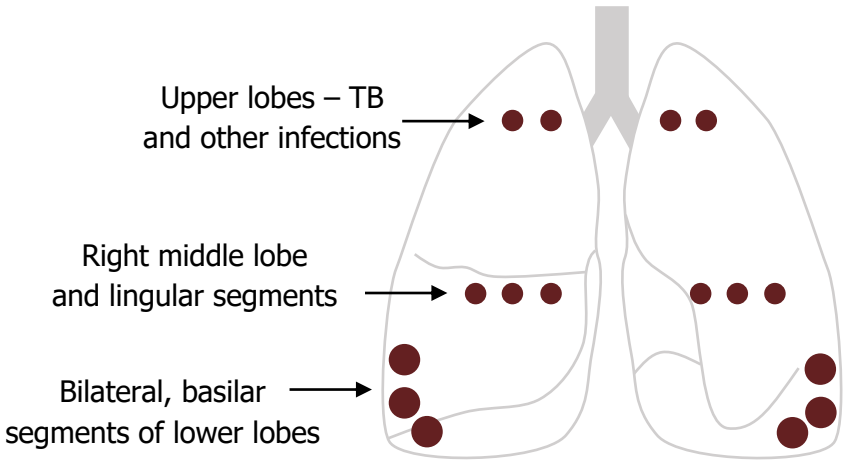
Upper lobes – TB
and other infections
Right middle lobe
and lingular segments
Bilateral, basilar
segments of lower lobes